

Image of the Month

Featuring FF450^{plus}

Images Courtesy of: Krieger Eye Institute, Sinai Hospital, Baltimore, MD | Philip H. Scharper Jr., MD

Diagnosis: Combined branch retinal artery, retinal vein occlusion

Ophthalmic Photographer: Marcia A. Herman, BFA

Captured with: FF450^{plus} with Canon and Pike 4.2



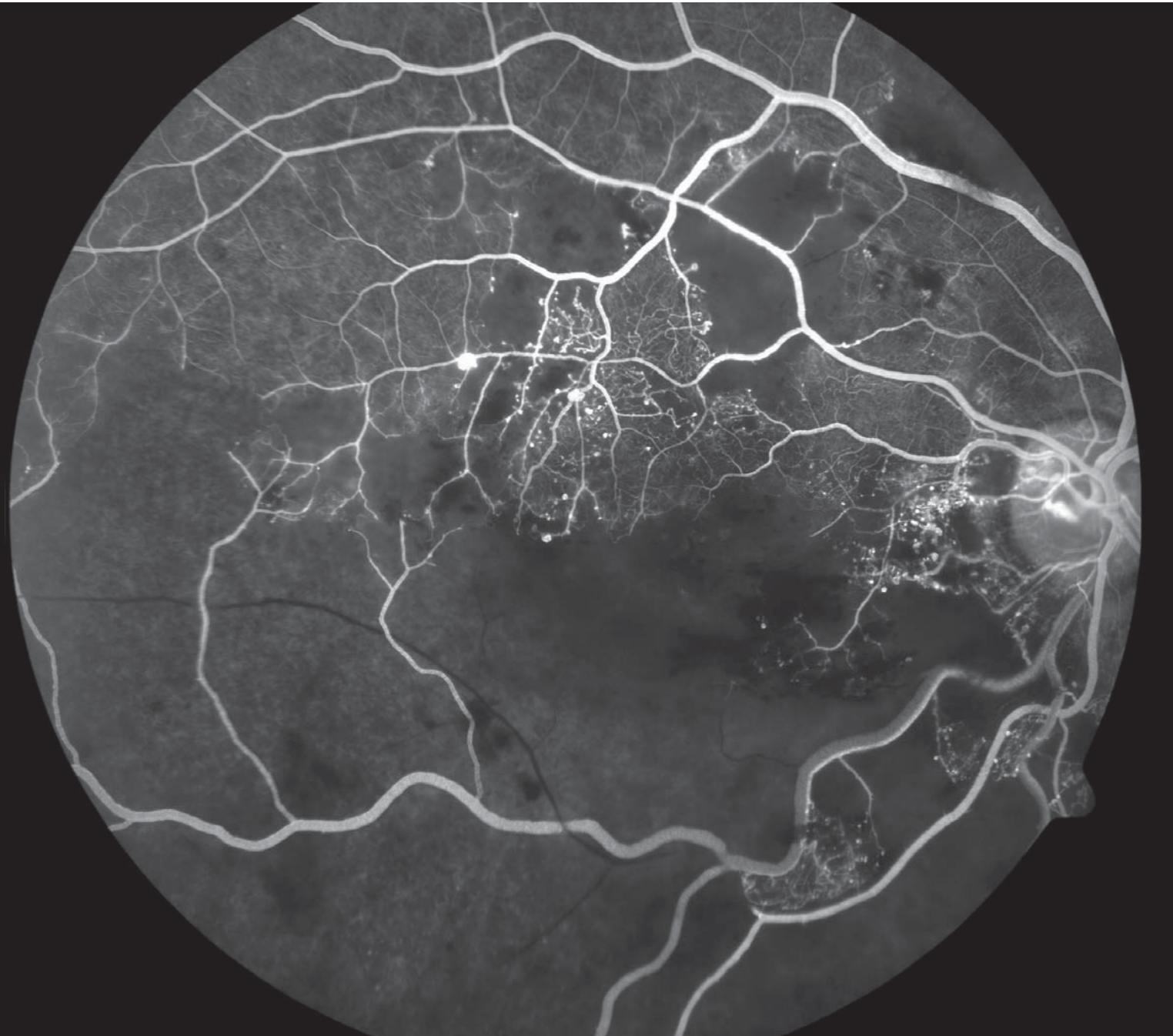

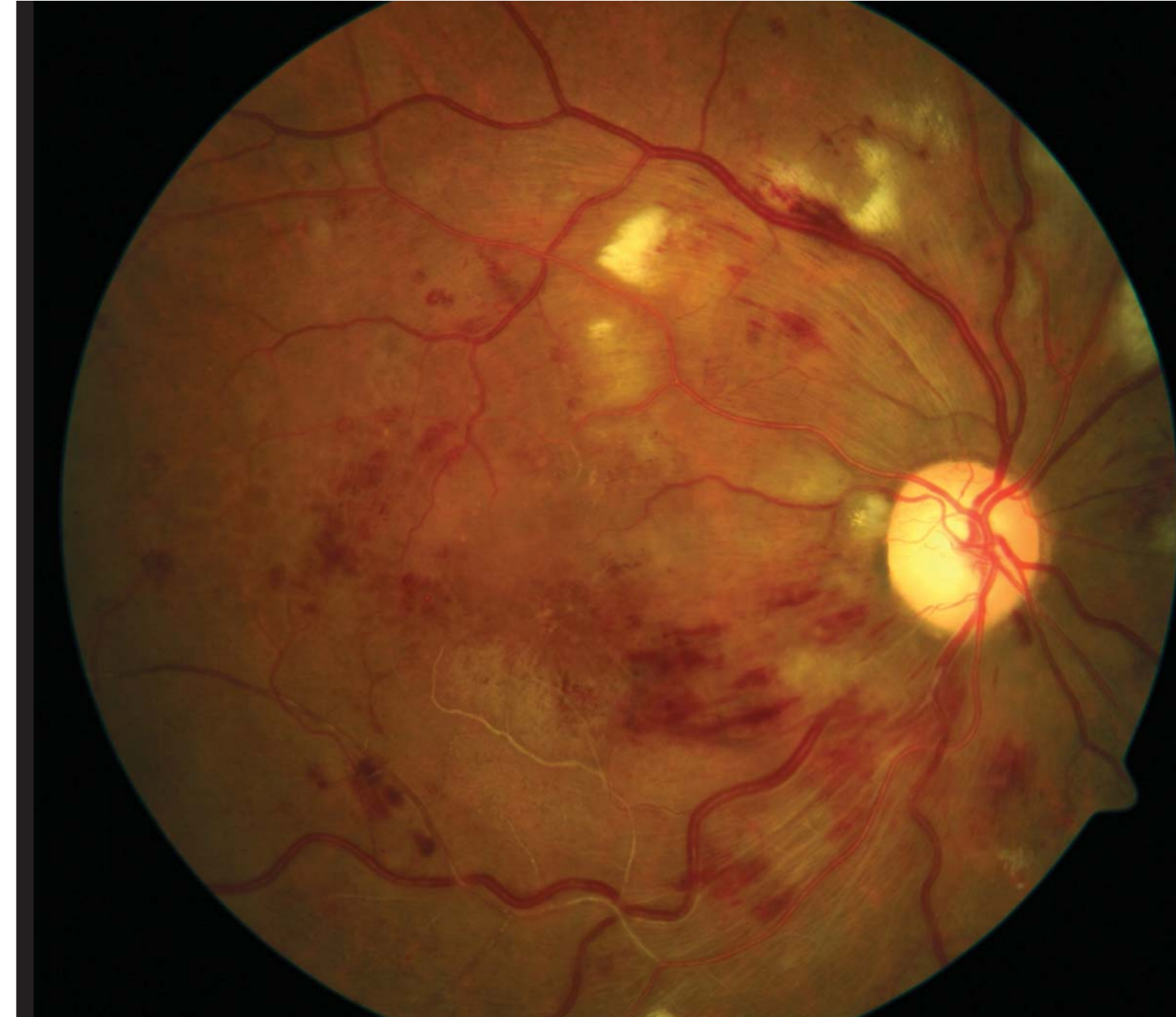

View more ZEISS OCT and Fundus images online at www.retinalphysician.com

Carl Zeiss Meditec, Inc. 800-342-9821 www.meditec.zeiss.com/cirrus

© 2012 Carl Zeiss Meditec, Inc. CAM.4092. 0112



We make it visible