

Image of the Month

featuring the FF 450^{plus}



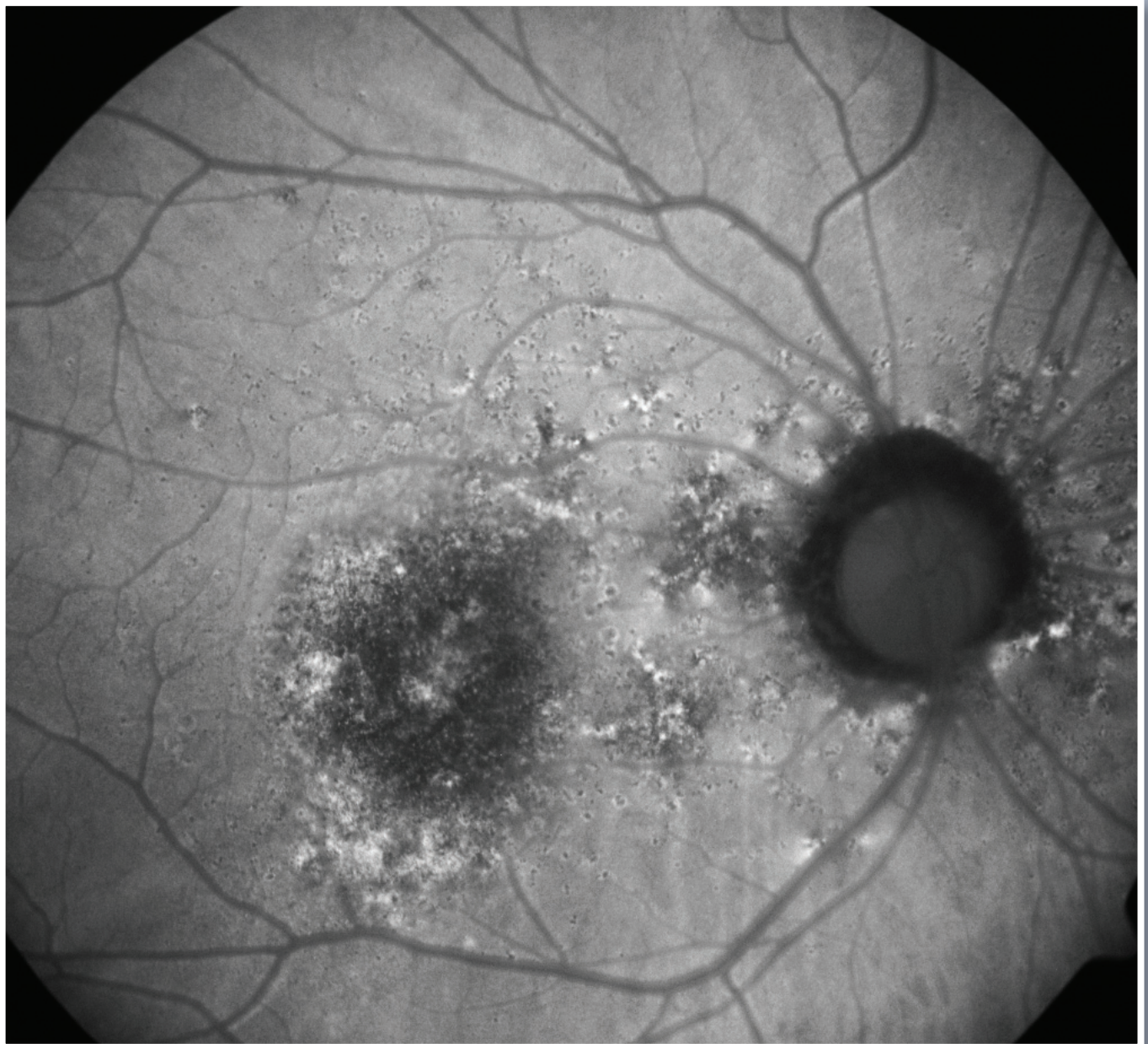

Diagnosis: Age-related Macular Degeneration

Contributed by: Michael Wadzinski, MD, Mary Hansen, COA
Wadzinski Eye Care, Sioux City, IA

Image captured with: FF 450+N Visupac 4.4 with Autofluorescent Filter Set
and AVT Pike 421B sensor