

Photograph of the Month



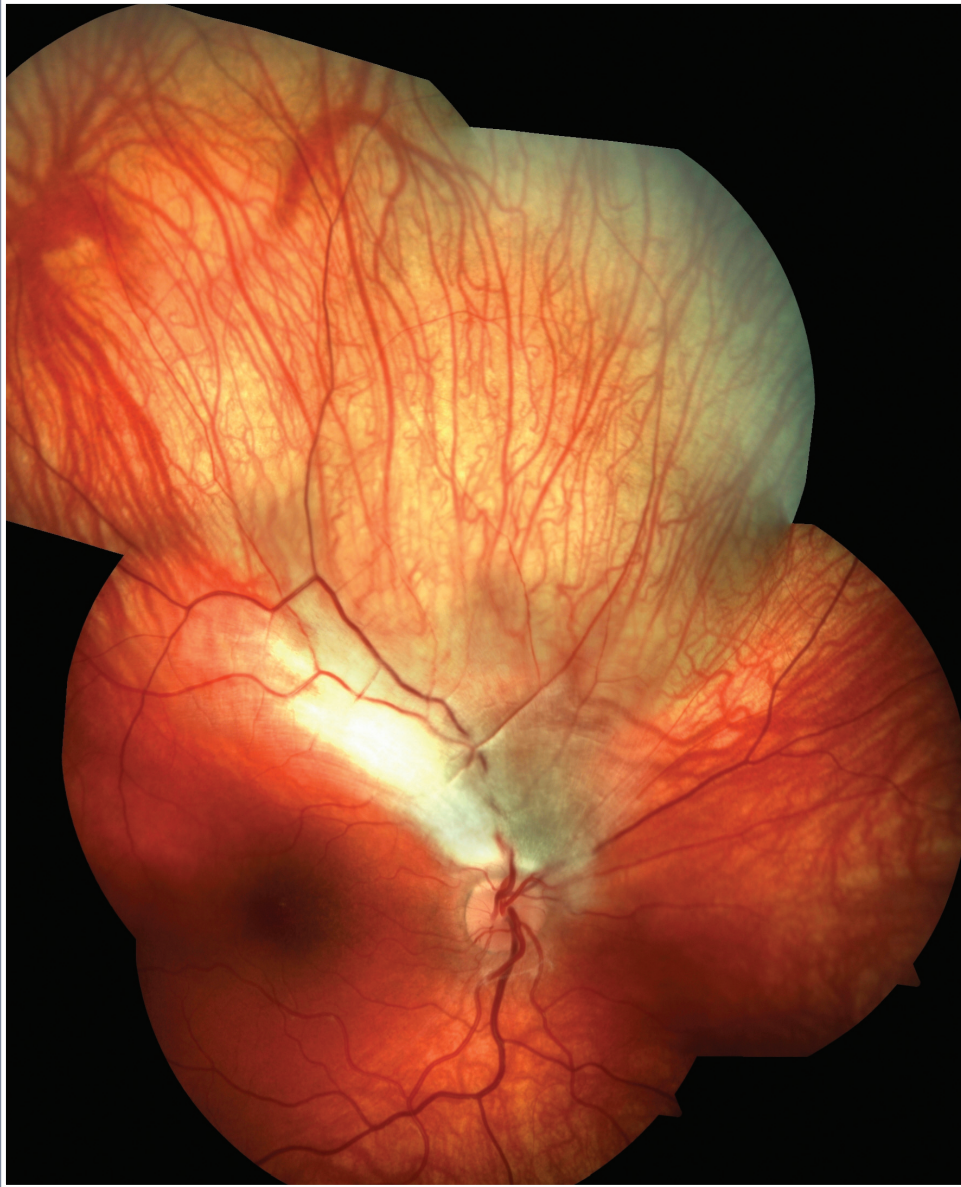

Contributed by: Ryan Steinke, COMT, Rockyview Eye Clinic, Calgary AB

Image captured with: VISUCAM PRO [™]

Diagnosis: Myelinated nerve fiber layer